

NIJJAR LAB & DIAGNOSTIC CENTRE

51/1, COURT ROAD, OPP.	CHURCH, NEAR G.P.O., AMRITSA	R. PHONE: 222	6634, 2212433, 2221433, 5008285	
	NOT FOR MEDICO LEGAL PURPOSES		Website : www.nijjarscans.com	
DR. INDER BIR SINGH NIJJAR M.D. (Radiodiagnosis)	DR. KARAMJIT SINGH GILL. M.D. (PATH)JIPMER		DR. RENUKA BAJAJ M.D. (Microbiology)	
Report No. : 36 Patient's Name : Mr.Satyapal Ref By : : Dr.Y.R.Khanna	Gold Medalist Pondicherry University Dated : Age & S	03/07/2005 Sex : M		
Investgation	Result	Unit	Normal Value	
HAEMTOLOGY				
Haemoqlobin	10.8		[13-16] qms.	
TLC:	6,400		8, <mark>000/cummE4000-11000</mark>	
DLC:	- Contractor			
Neutrophils	64		%E 50-753	
Lymphocytes	29		%520-403	
Monocytes	02		%C 1-4 0	
Eosinophils	05		%[1-6]	
ESR :	28		.in 1st/hrs.[0-15]	
URINE REPORT : (Done By CLIWITEK Urine Cher Volume : 20 c.c	mistry Automatic Analyzer) Blood	: Nil		
Colour : P.Yellow	рH	: 6.5		
Turbidity : Clear	Protein	: Nil		
Glucose : Nil	Nitrite	: Nil		
Bilirubin : Nil	Urobilinogen	: 0.2		

Microscopic Exam :Rare Leucocytes seen / H.P.F.

Medical Technologist

Specific Gravity :

Ketone bodies 🔹 Nil

thologist

2

IF THE RESULT (S) OF THE INVESTIGATION (S) IS/ARE ALARMING OR UNEXPECTED, THE PATIENT/CONSULTANT IS ADVISED TO CONTACT THE LABORATORY IMMEDIATELY FOR A RECHECK

Bile Salts

Bile Pigment

Capt. Dr. Y.R. Khanna M.B.B.S. EX-AMC

> Residence : 37-Rani Ka Bagh, Amritsar - 143001 Tel.: 2210514

Clinic : Partap Bazar, Chheharta, Amritsar. Tel. : 2256333

Date: 3-7-0)

4ge - 85419. Satyapal uge-05411 pr Dange Storer Guauchand

Ade 1. H6% TLCDLC ESR V2 U/S Abdomen 3. RE flad 4 Guplete velin 15 × fey Chest PAVICES -72

* please que reardin Construir Thanlog

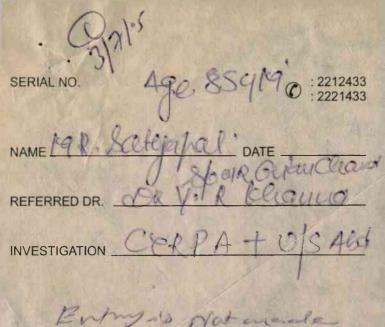



NIJJAR SCAN & DIAGNOSTIC CENTRE

NOT FOR MEDICO LEGAL PURPOSES (EMERGENCY SERVICES 24 HOURS)

DR. INDER BIR SINGH NIJJAR M.D. (Radiodiagnosis) Radiologist & Consultant Sonologist DR. JATINDER PAL SINGH M.D. (Radiodiagnosis) Radiologist & Consultant Sonologist DR. VIJINDER ARORA (SONIA) M.D. (Radiodiagnosis) Radiologist & Consultant Sonologist DR. REKHA ABROL M.D. Ph.D. (Radiodiagnosis) Radiologist & Consultant Sonologist DR. RAHUL CHOPRA M.D. (Radiodiagnosis) Radiologist & Consultant Sonologist

PATIENT NAME

: Mr. Satyapal Dang S/O Mr. Gian Chand : Dr. V.R. Khanna 85yrs M

DATE: 3-Jul-05

CONSULTANT

ULTRASOUND REPORT :

The liver is of normal shape & size. It is showing normal echopattern. No S.O.L. is detected in it.

The gall bladder is of normal shape & size and shows normal wall thickness. No mass or calculus is detected in it.

The common duct is of normal caliber. No mass or calculus is detected in it.

The pancreas and spleen are normal.

Both kidneys are of normal size. The right kidney measures 9.5cm and left kidney measures 8.5cm in length. The parenchymal thickness and cortical echogenecity are normal. No calculus or hydronephrosis is detected in either of them. A few cysts are seen in both kidneys. The largest measuring 21mm in diameter is seen in the peripelvic region of right kidney.

The urinary bladder is distended. It is showing thickening of its wall. No mass or calculus is detected in it. The residual urine is **15cc's.**

The prostate is enlarged in its size. Its approximate weight is 26g. It is showing normal echopattern. Calcification is seen in it. No nodule is detected in it.

No free fluid is seen in the abdomen.

A few enlarged lymphnodes are observed in the right iliac region. The largest measures 17 X 10mm in size.

The duodenum is showing some degree of thickening (Advised Endoscopy for further evaluation).

IMPRESSION : - ABDOMINAL LYMPHADENOPATHY - HYPERTROPHY OF PROSTATE GRADE I.

> (DR. INDERBIR SINGH NIJJAR) M.D



NIJJAR SCAN & DIAGNOSTIC CENTRE

NOT FOR MEDICO LEGAL PURPOSES (EMERGENCY SERVICES 24 HOURS)

DR. INDER BIR SINGH NIJJAR M.D. (Radiodiagnosis) Radiologist & Consultant Sonologist

DR. JATINDER PAL SINGH M.D. (Radiodiagnosis) Radiologist & Consultant Sonologist DR. VIJINDER ARORA (SONIA) M.D. (Radiodiagnosis) Radiologist & Consultant Sonologist DR. REKHA ABROL M.D. Ph.D. (Radiodiagnosis) Radiologist & Consultant Sonologist DR. RAHUL CHOPRA M.D. (Radiodiagnosis) Radiologist & Consultant Sonologist

DATE:

03/07/2005

PATIENT NAME CONSULTANT MR. SATYAPAL 85 YRS / M. DR. Y.R. KHANNA

X-RAY CHEST PA VIEW: -

- Soft tissue shadows and bony cage are normal.
- Heart size is normal.
- No lung lesion is seen.
- Both the domes of diaphragm are normal in position and configuration.
- Both CP angles are clear.

(DR. RAHUL CHOPRA) M.D.

51/1, Court Road, Opp. Church, Near G.P.O., Amritsar. Tel.: 2212433, 2221433 Website: www.nijjarscans.com